

PATIENT

A

STUDY: ID=47750
CT HEAD W/O CONTRAST
Acc#=#

Ref=
Perf=
Read=#

06.41.20 - 06.44.54
Priors=0
Gantry Tilt 13.000000°

R

L



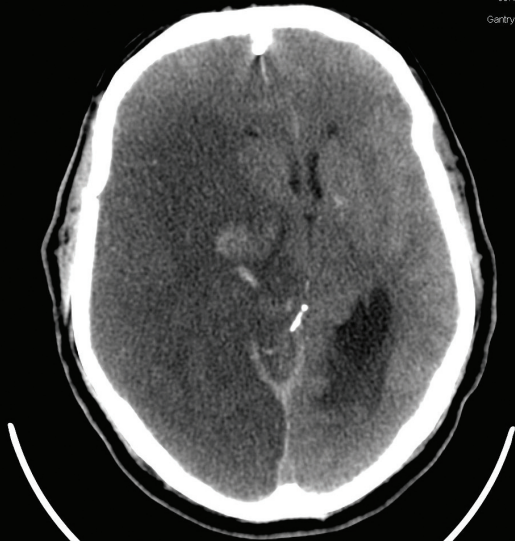

SERIES #3
06.42.08
Recon 2:
5.000000 thk / sp
Contrast=
PI=MONOCHROME2
512x512
FOV: 25.0cm x 25.0cm

SLICE:
H: 77.66 mm
W: 80 L: 40
Slice 12 of 28
Zoom=232%

P

Severe right hemispheric edema in a patient with basal ganglia hemorrhage. Note absence of sulci, most lateral and all of occipital horns of ventricles on affected side, with midline right to left shift.